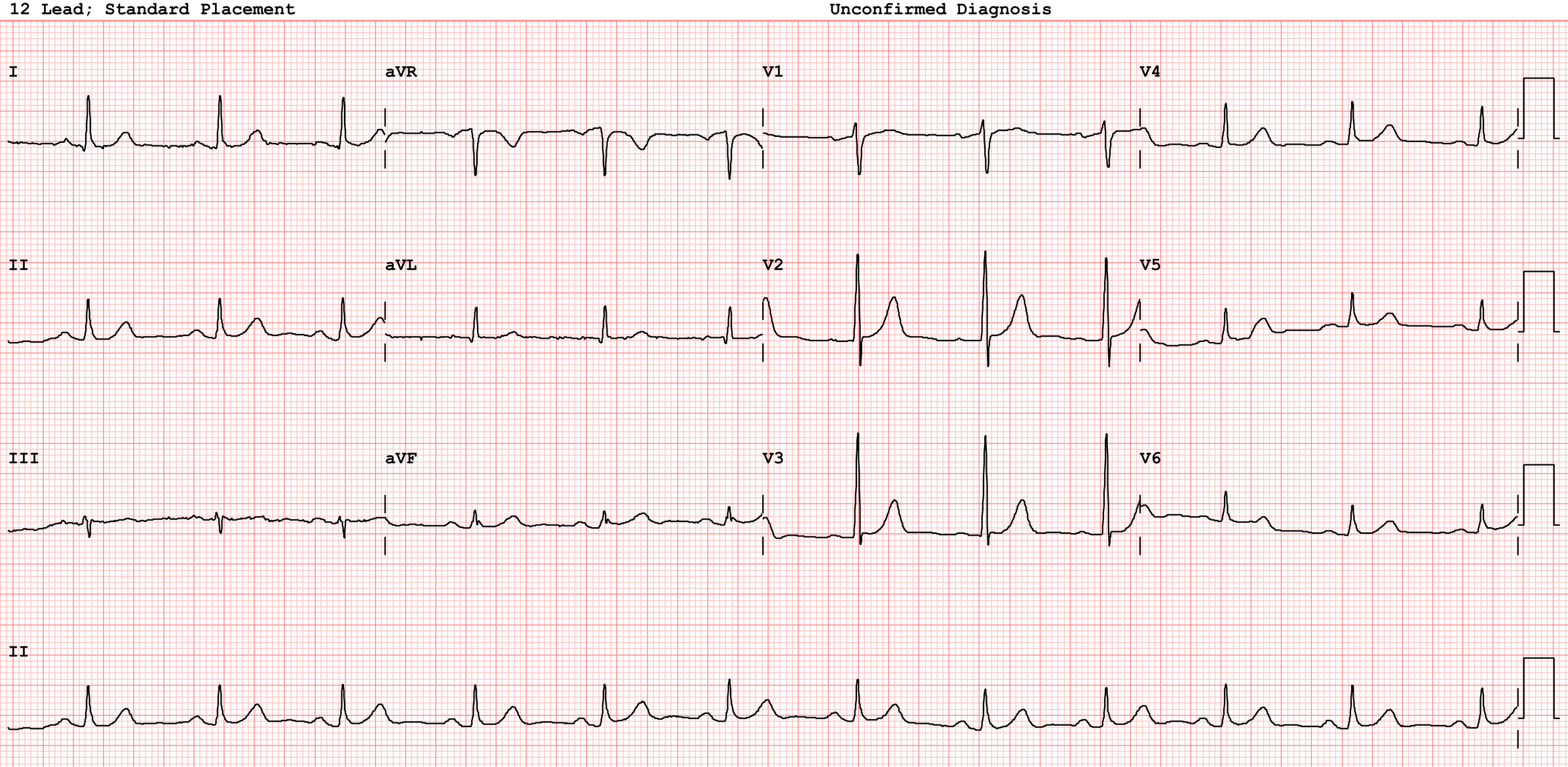
LAKSHMINARAYANA GOLI 01/03/2024 15:19:21

44 Years Male SRINIVASA HEART CENTRE,HNK,WGL.

Rate	71	. SINUS RHYTHM	normal P axis, V-rate 50- 99
RR	845	. ABNORMAL R-WAVE PROGRESSION, EARLY TRANSITION	QRS area>0 in V2
PR	174		
QRSD	81		
QT	371		
QTcB	404		
QTcF	392		
--AXIS--			
P	60		
QRS	31		
T	43		

- OTHERWISE NORMAL ECG -

12 Lead; Standard Placement Unconfirmed Diagnosis



Device: Speed: 25 mm/sec Limb: 10 mm/mV Chest: 10.0 mm/mV F 60~ 0.15-150 Hz 100B CL P?